

LÁMINAS DIAGNÓSTICAS
Biología Celular y Tisular
(PARTE HISTOLOGÍA GENERAL)
GRADO PODOLOGÍA 2025-2026

Departamento de Patología
Unidad de Histología

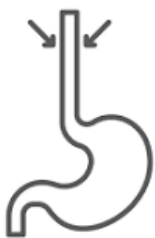

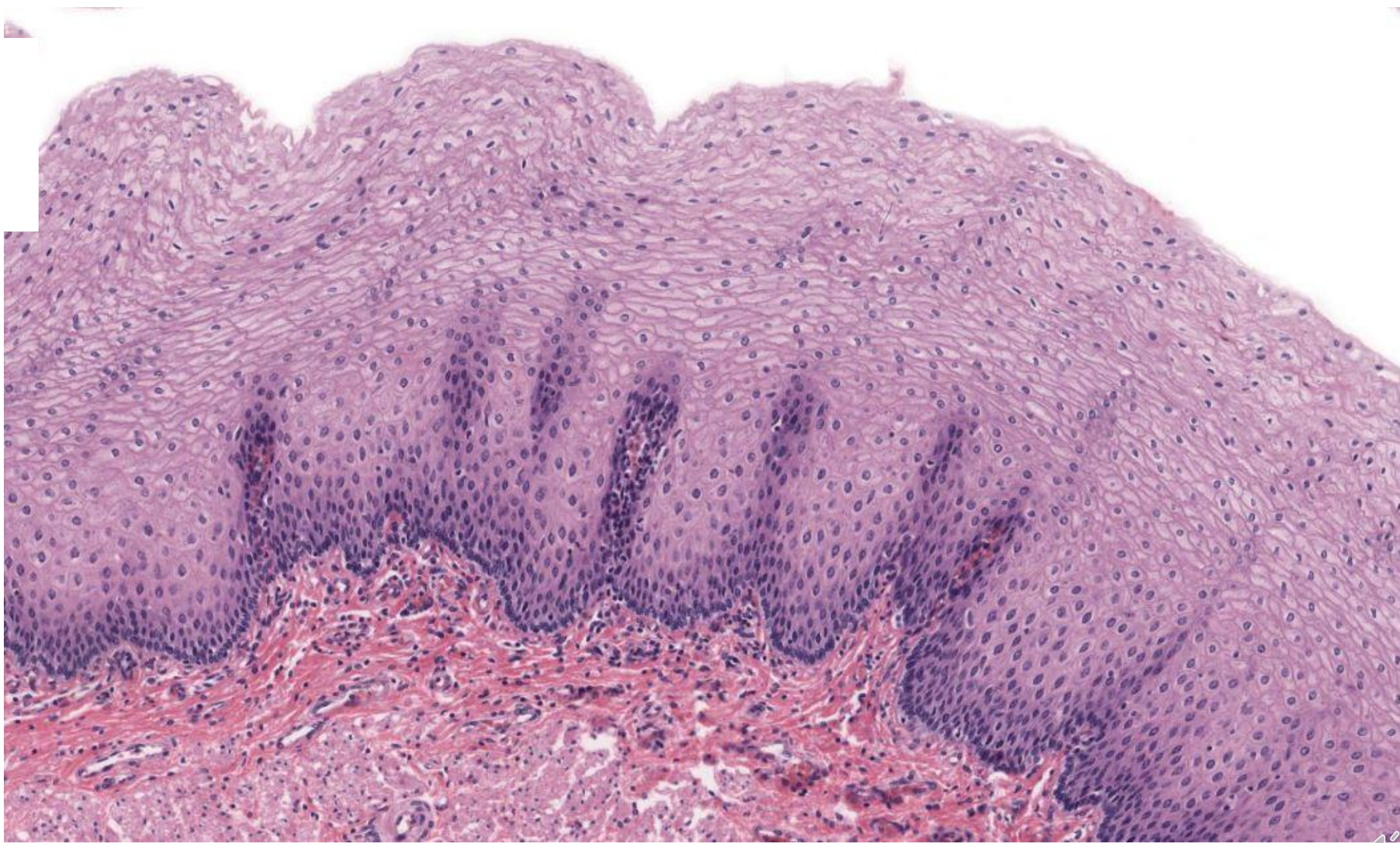

Lámina 1





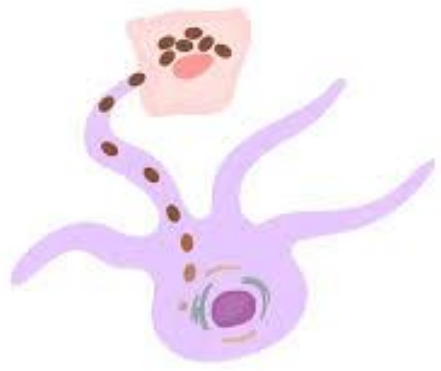

MELANIN TRANSFER

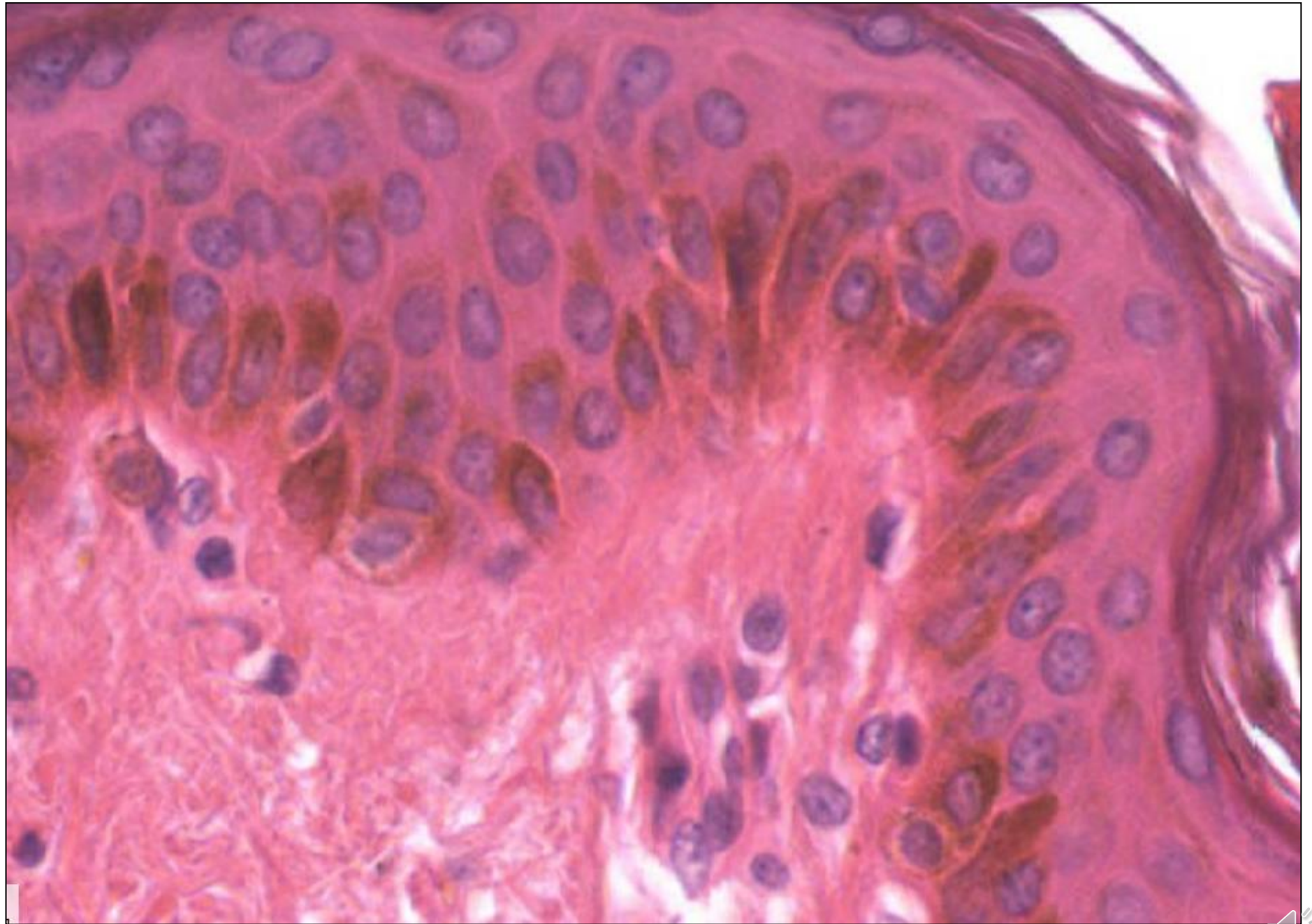

Lámina 2



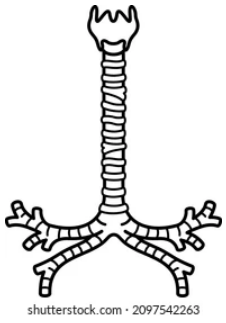

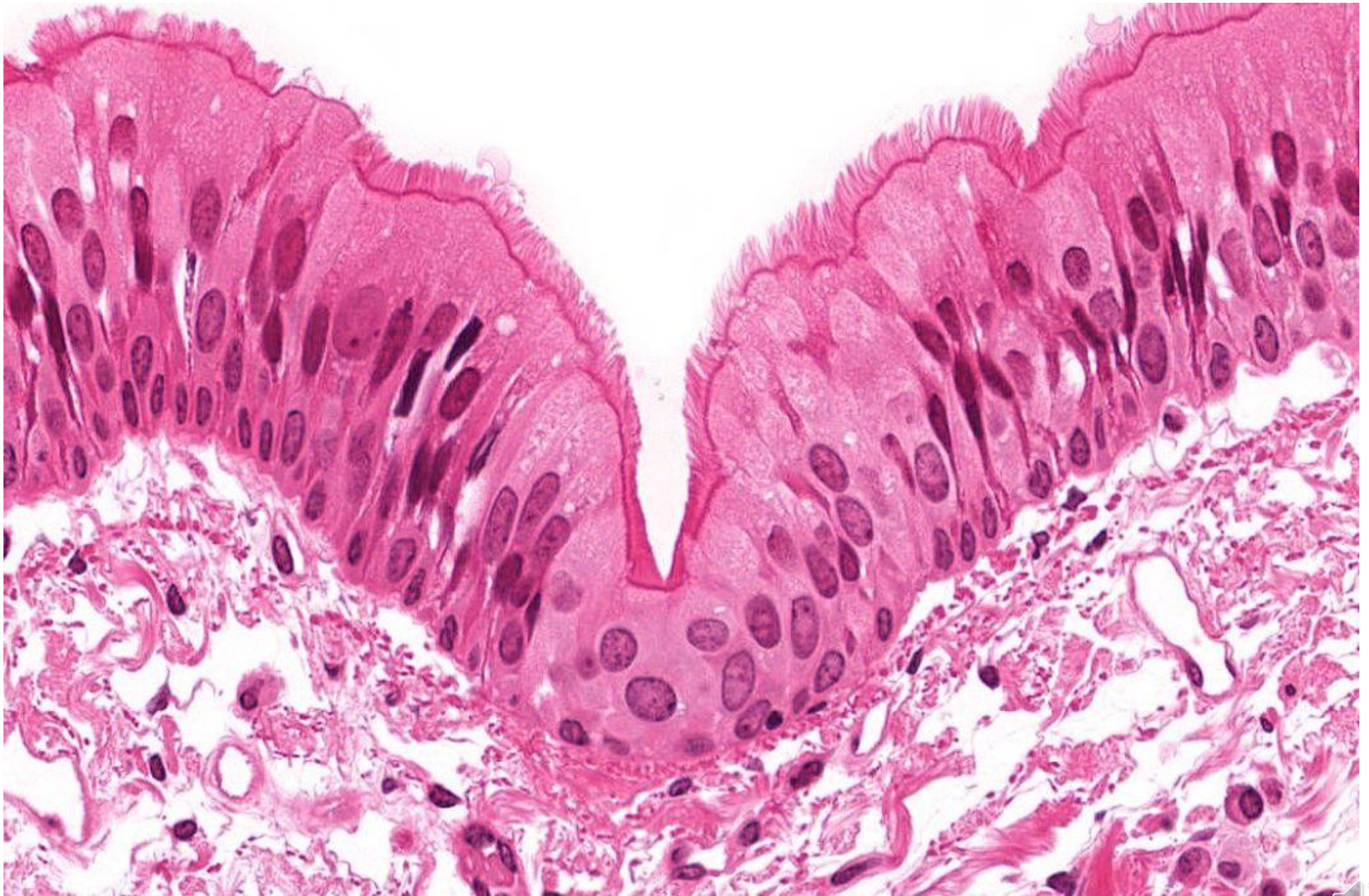

Lámina 3





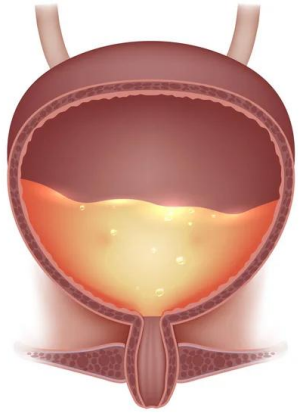

Distendida



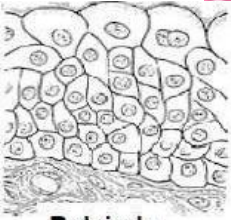

Relajada

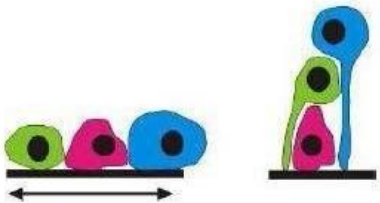

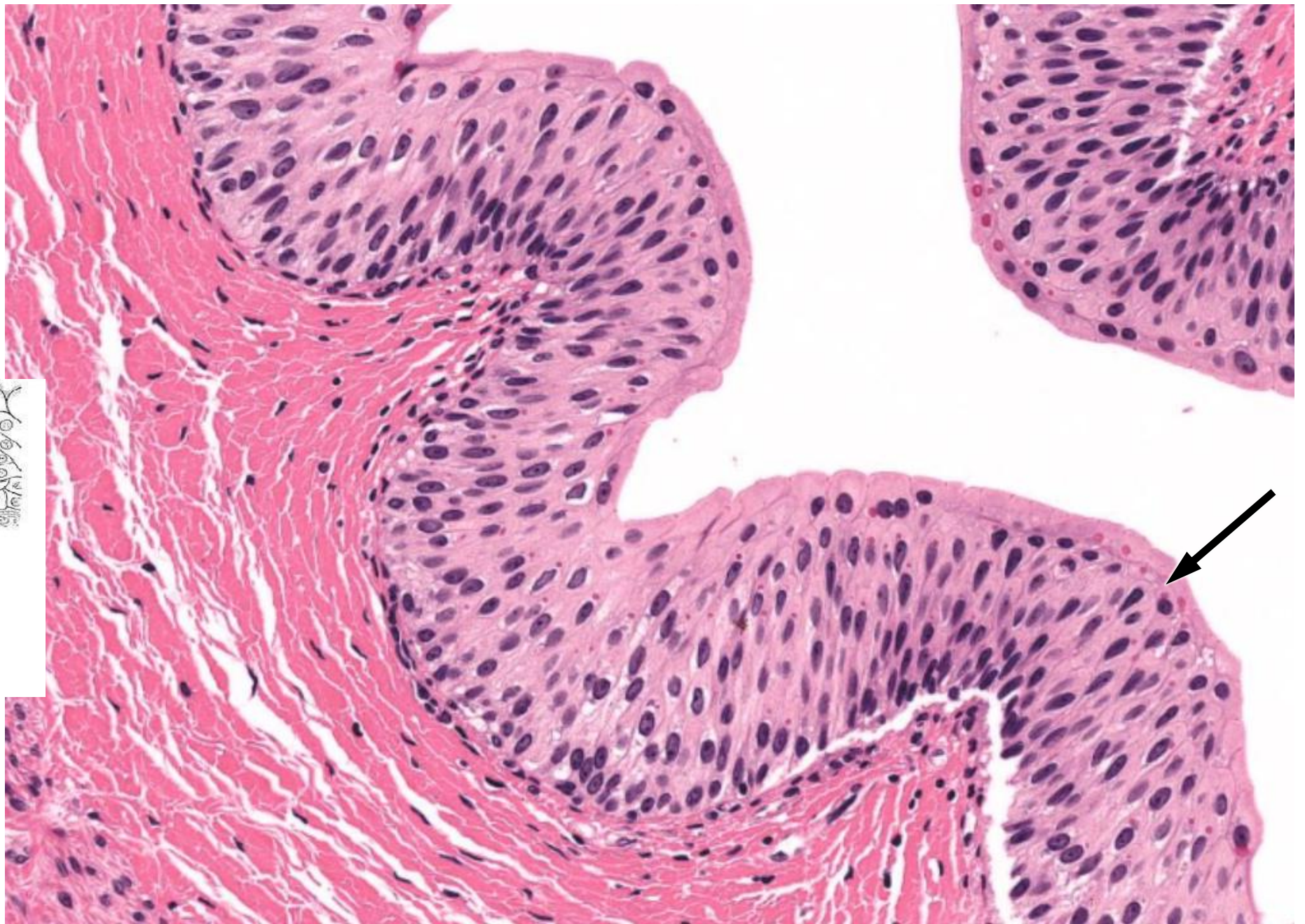

Lámina 4

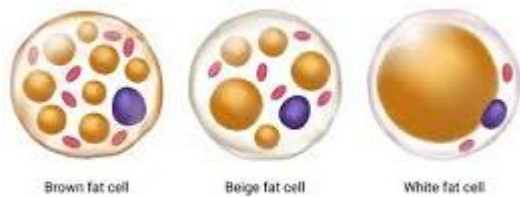

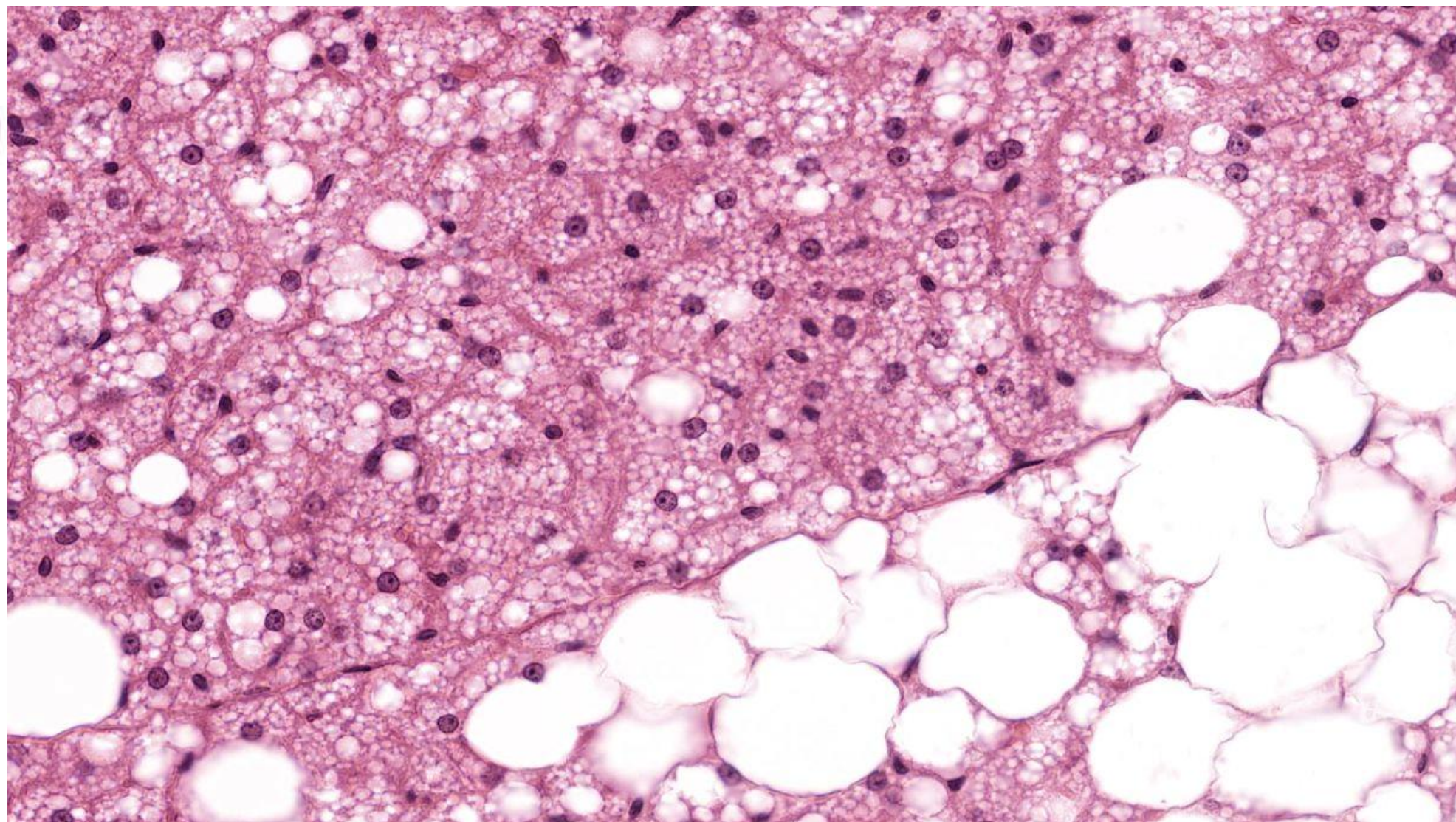

White fat cell

M.E

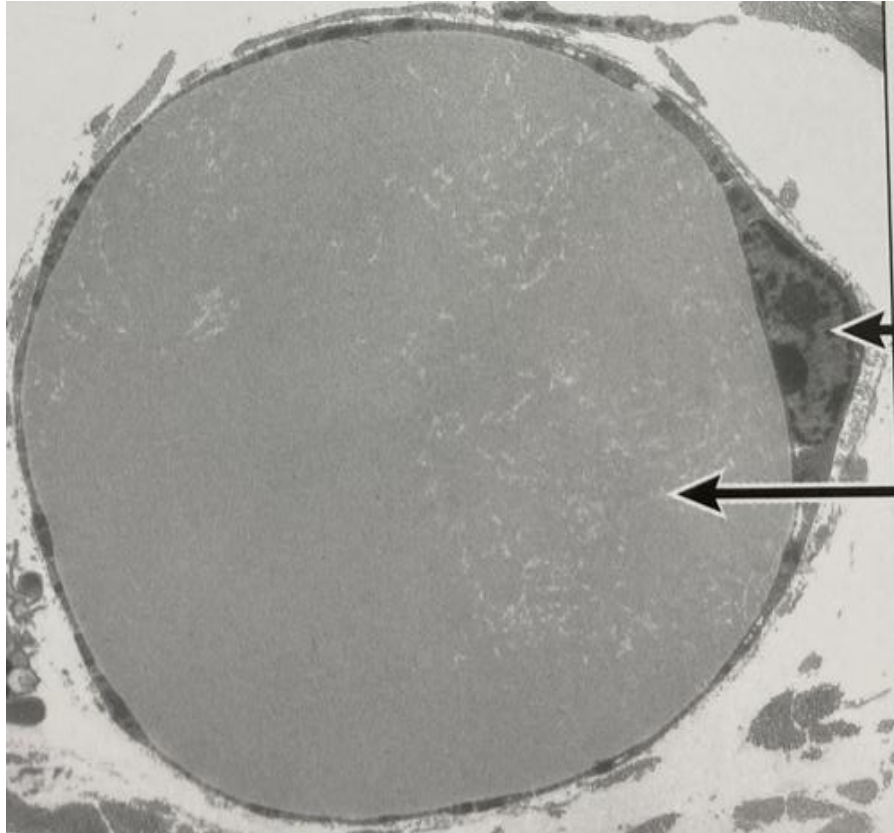

M.O



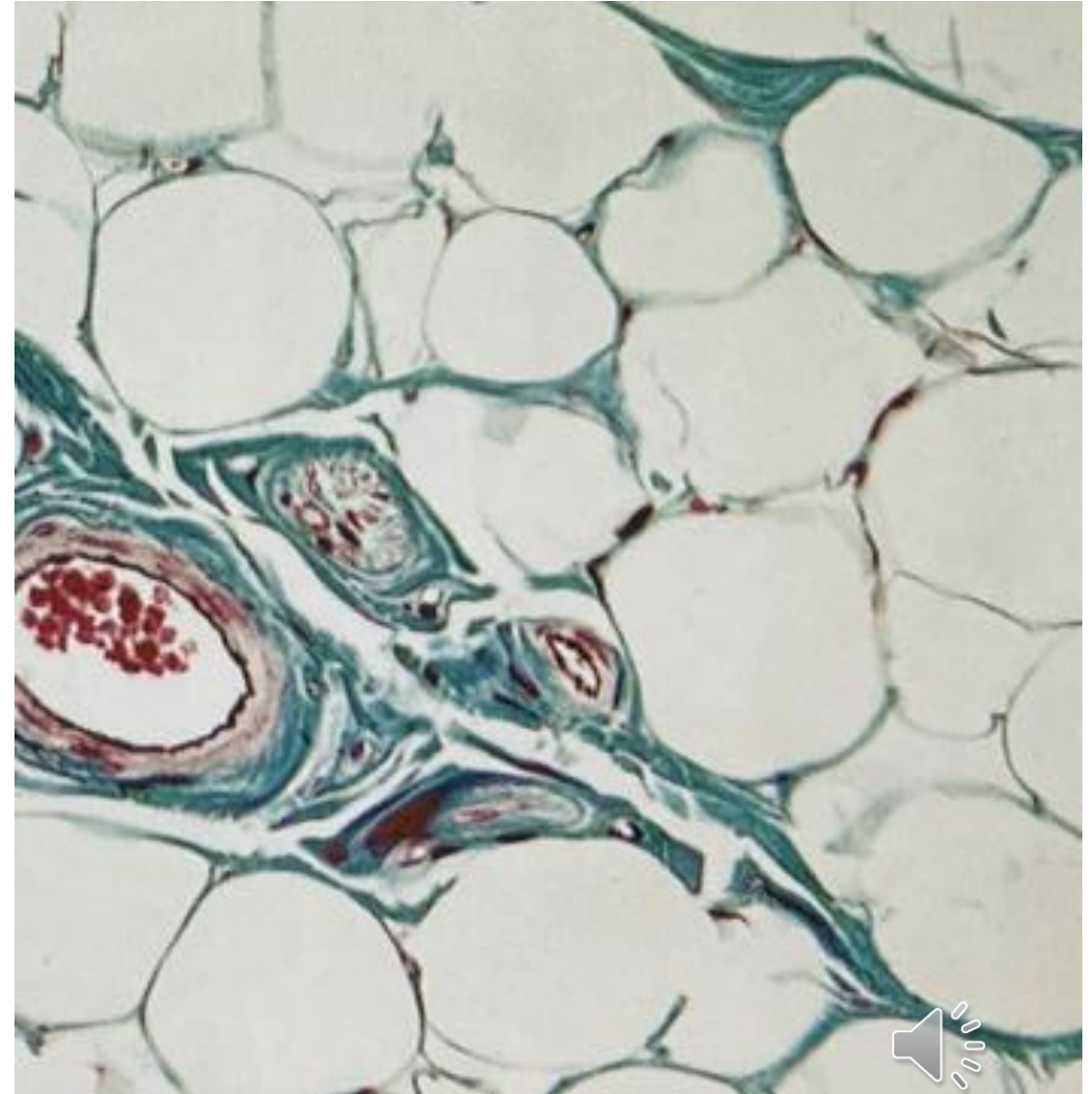

Neter Flashcards de Histología, W. Ovalle, P.C. Nahirney. Elsevier

Lámina 6



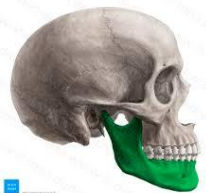

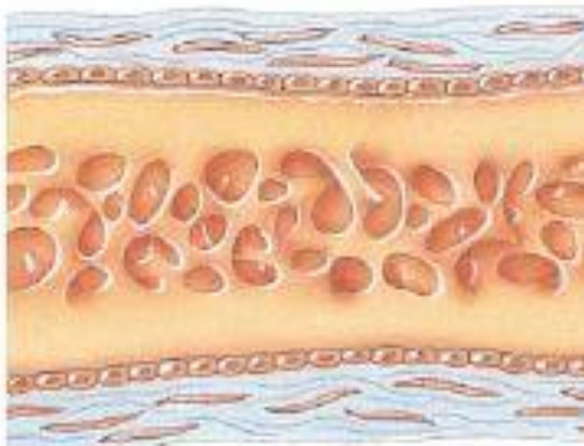

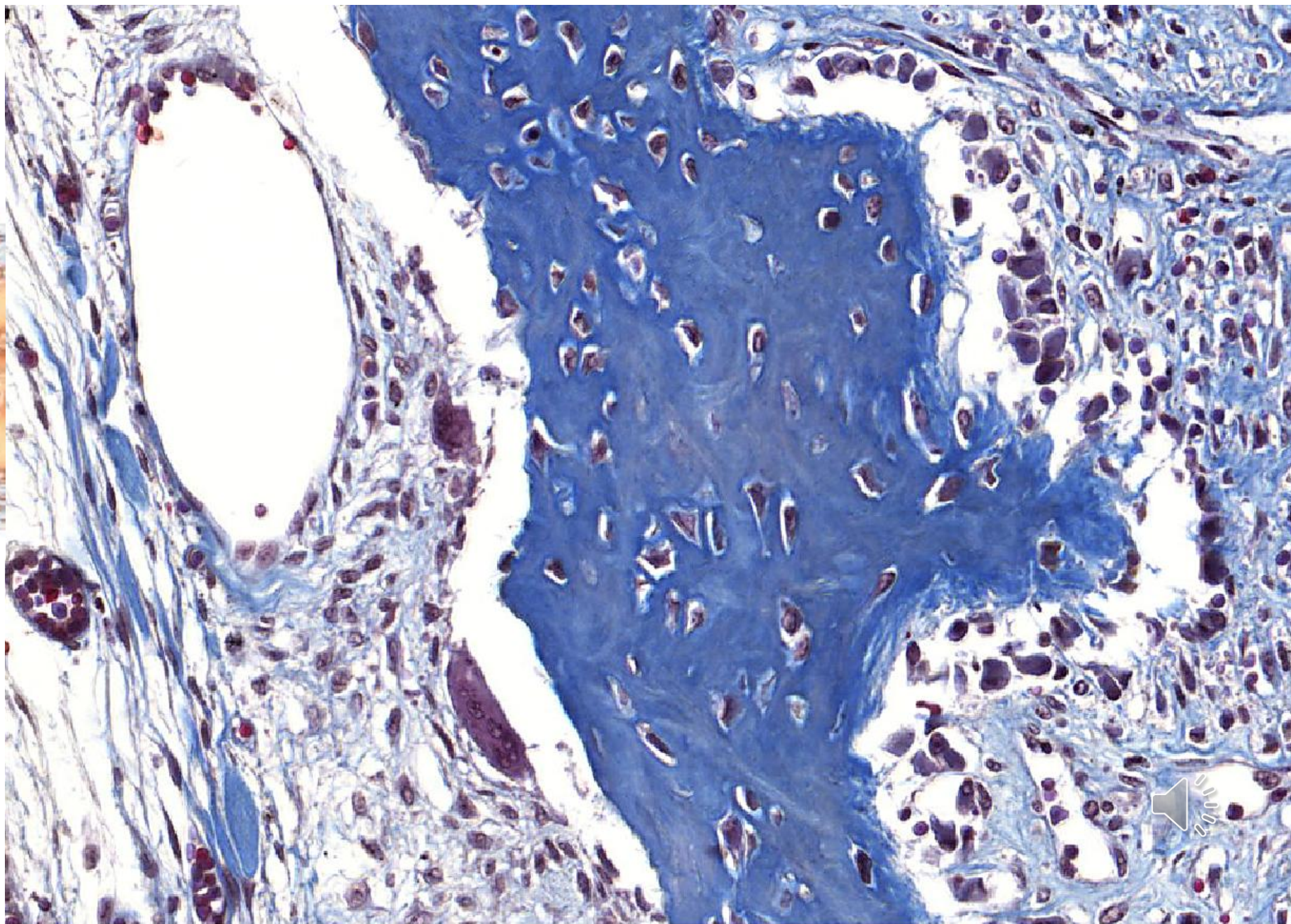

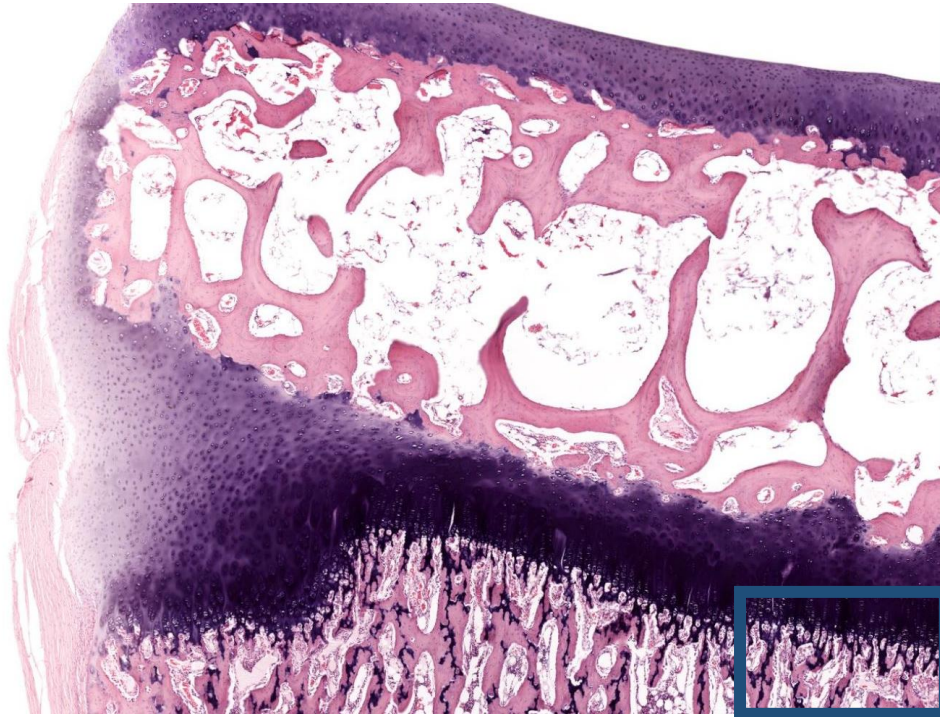

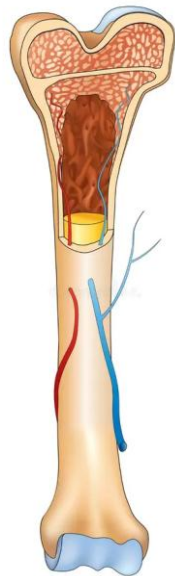

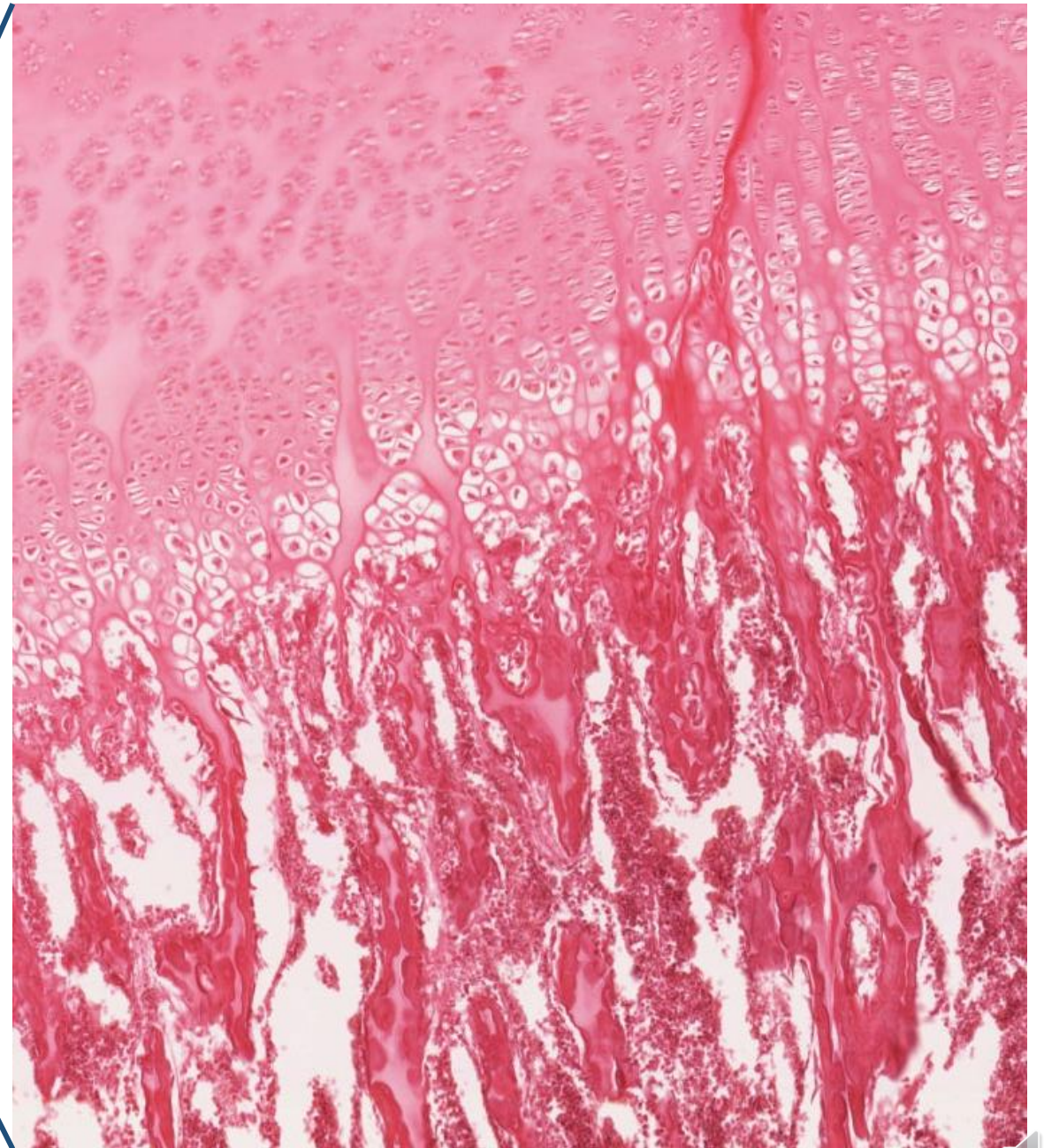

Lámina 8



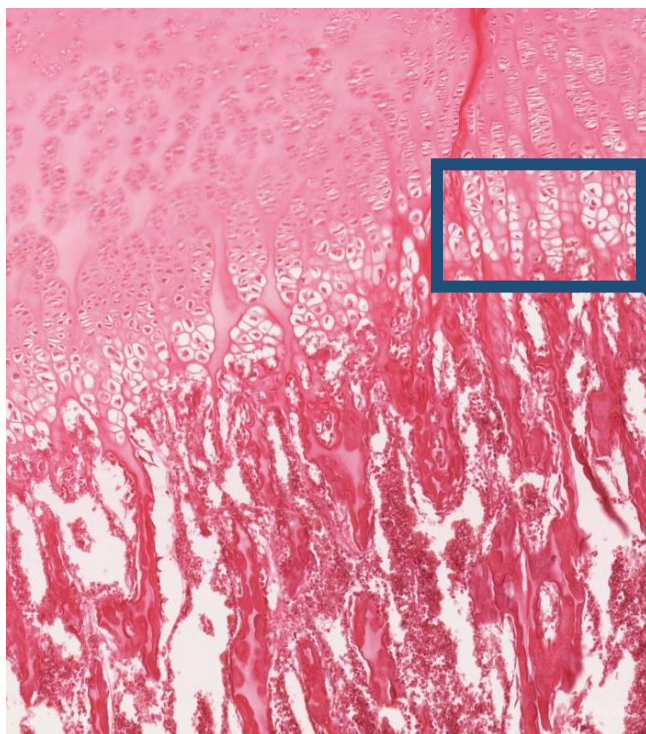

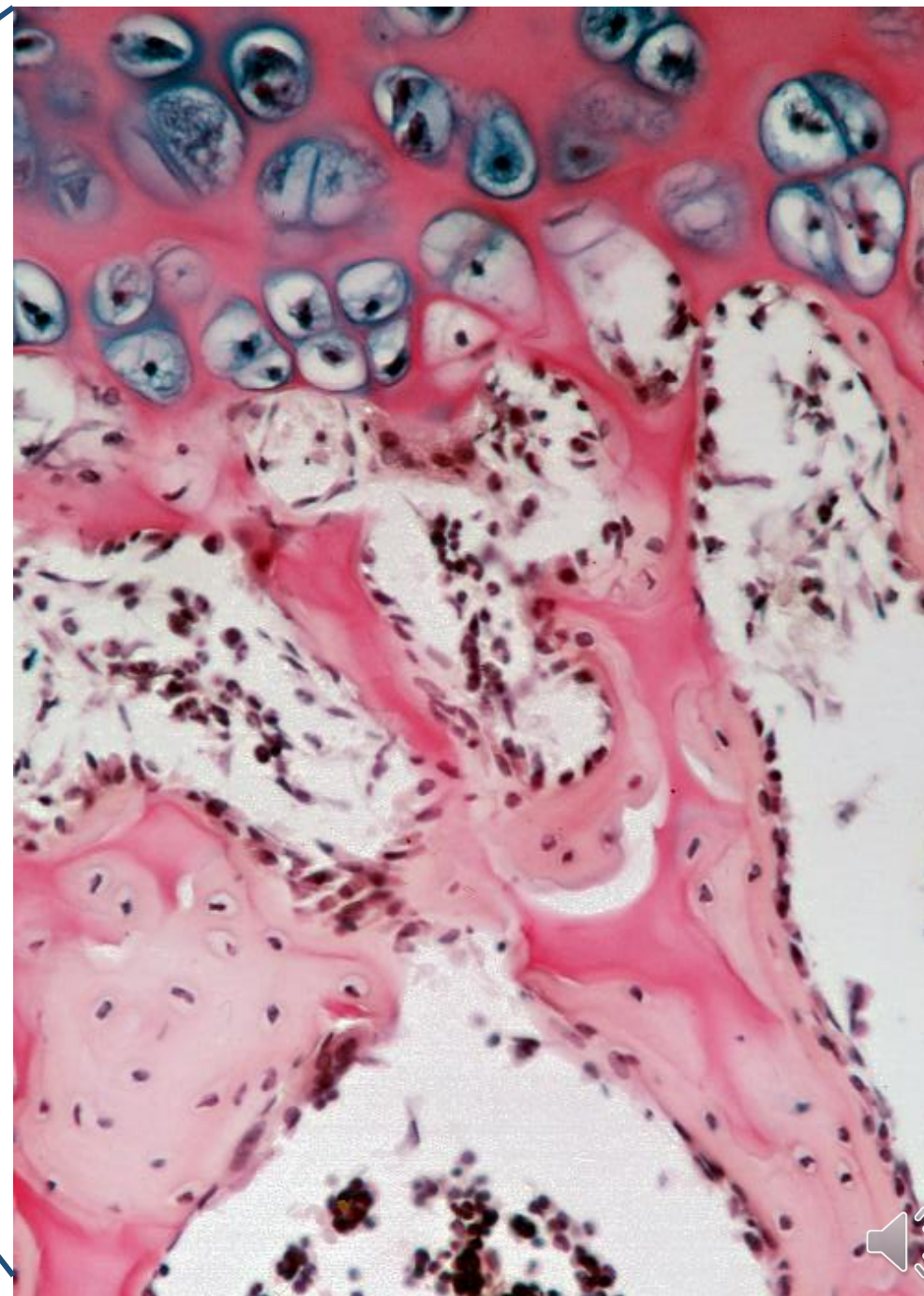

Lámina 9



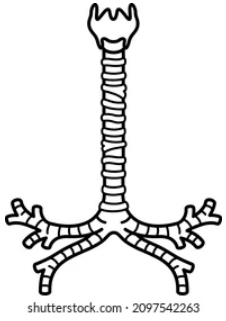

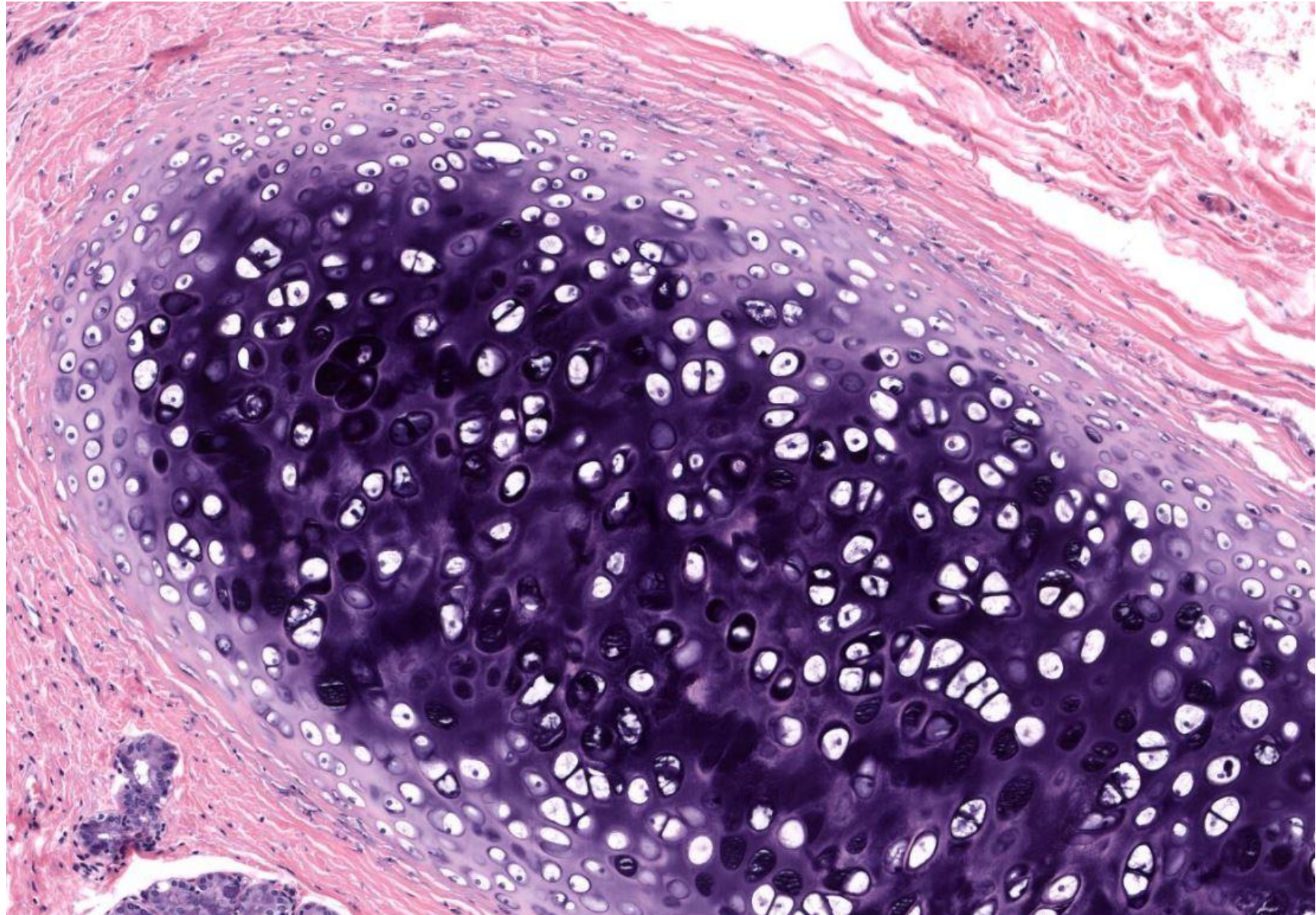

Lámina 10



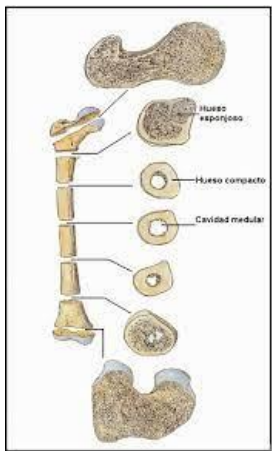

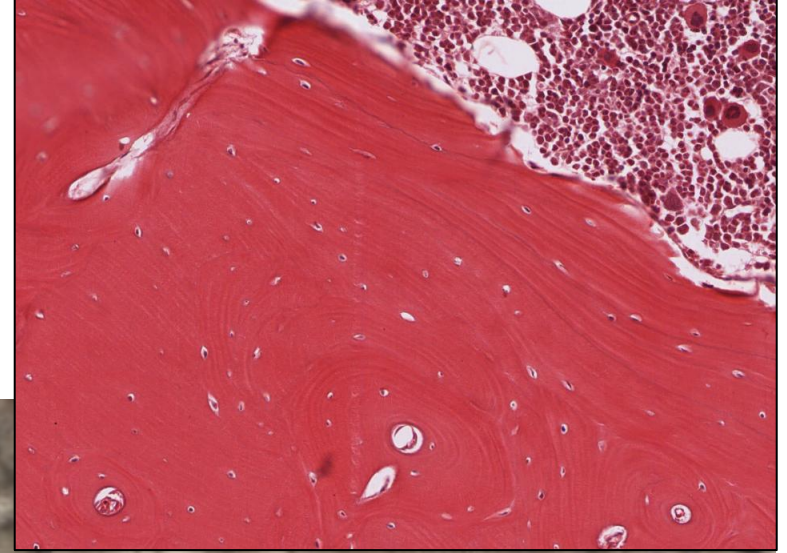

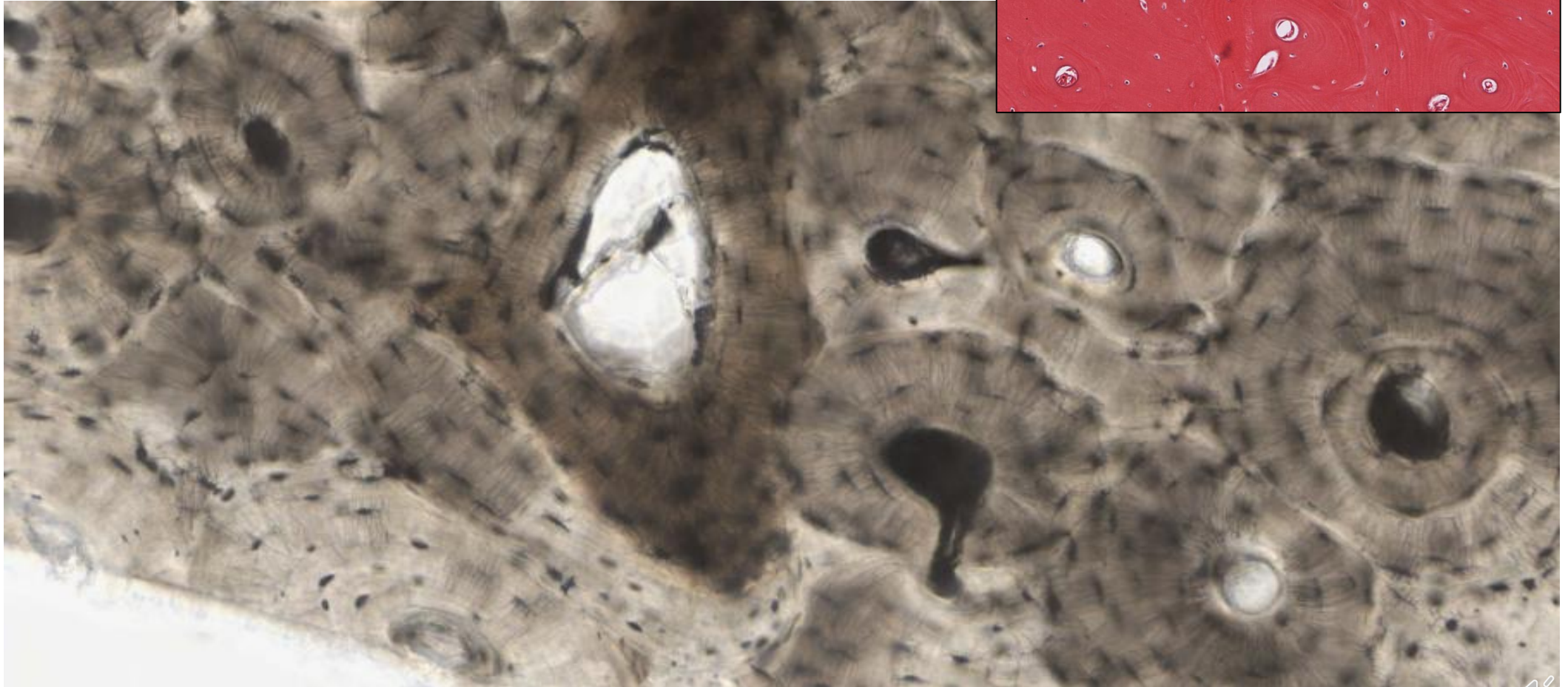

Lámina 11





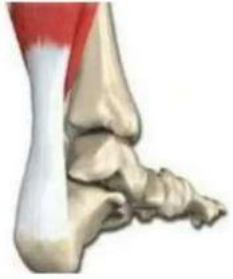

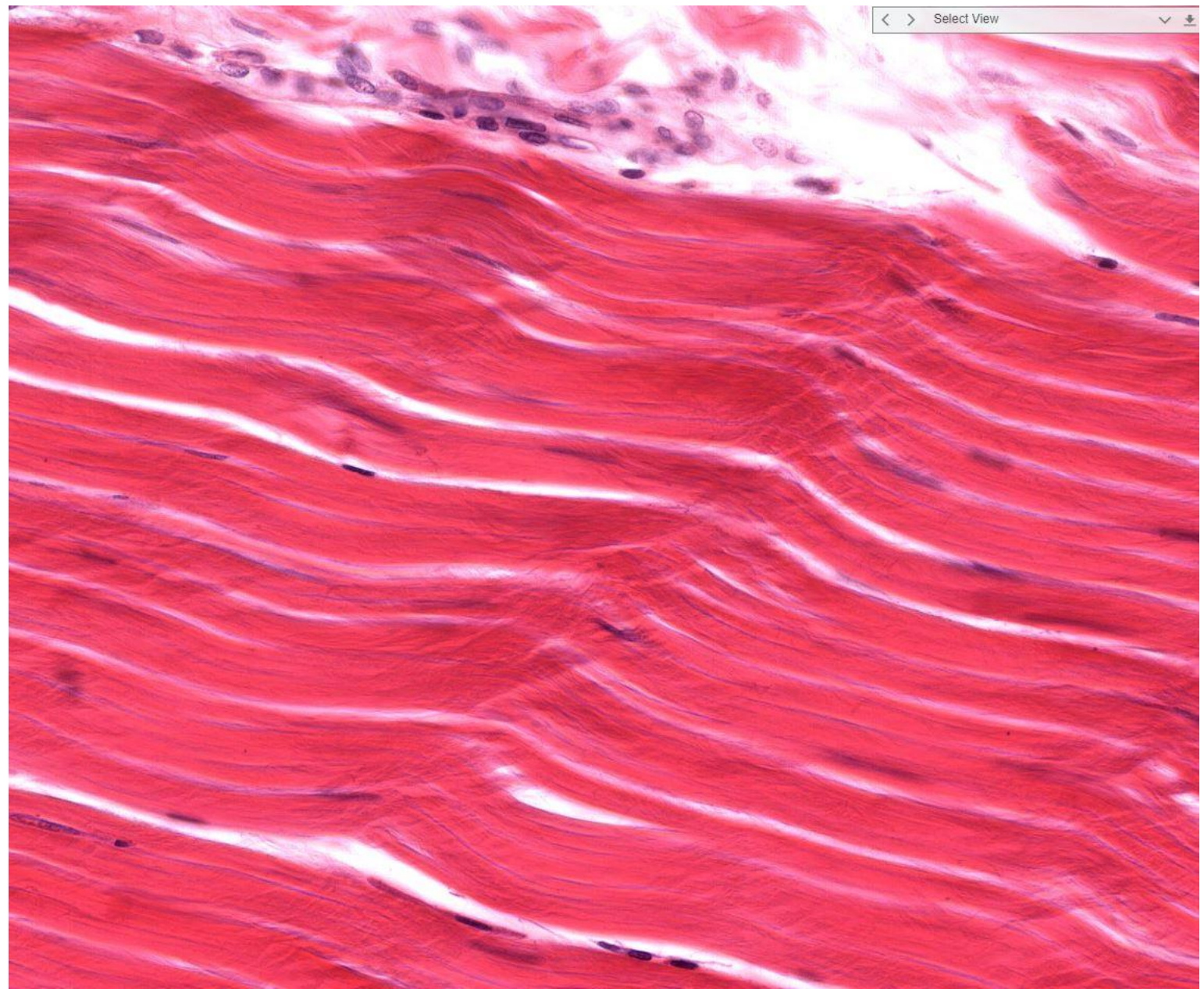

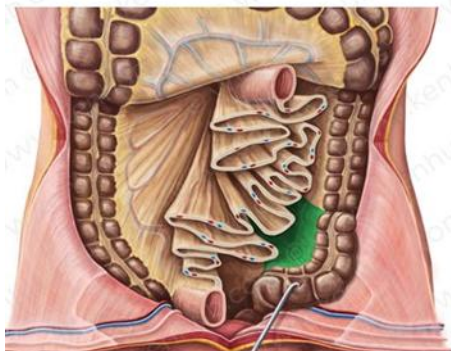

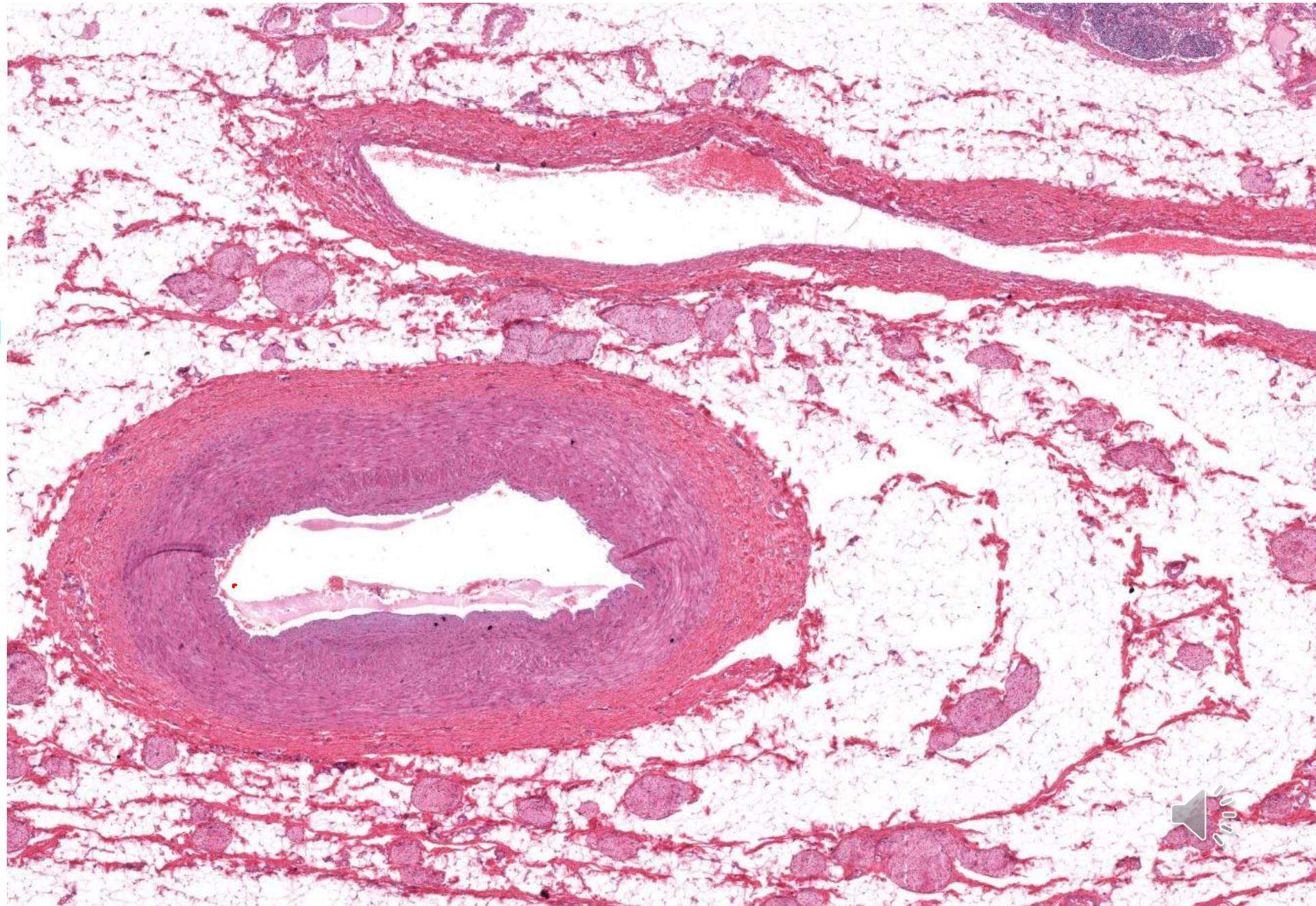

Lámina 13





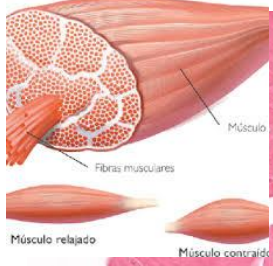

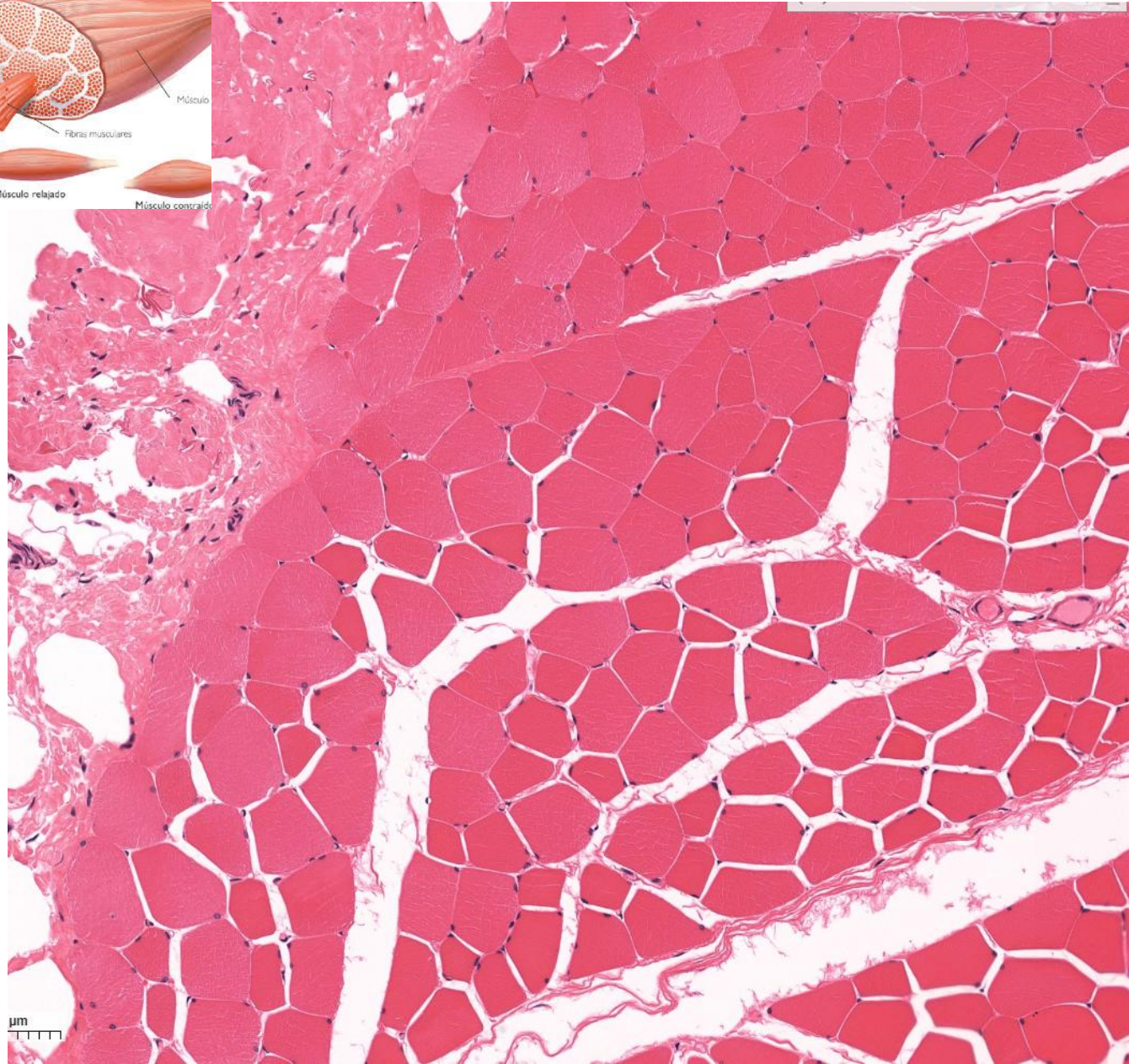

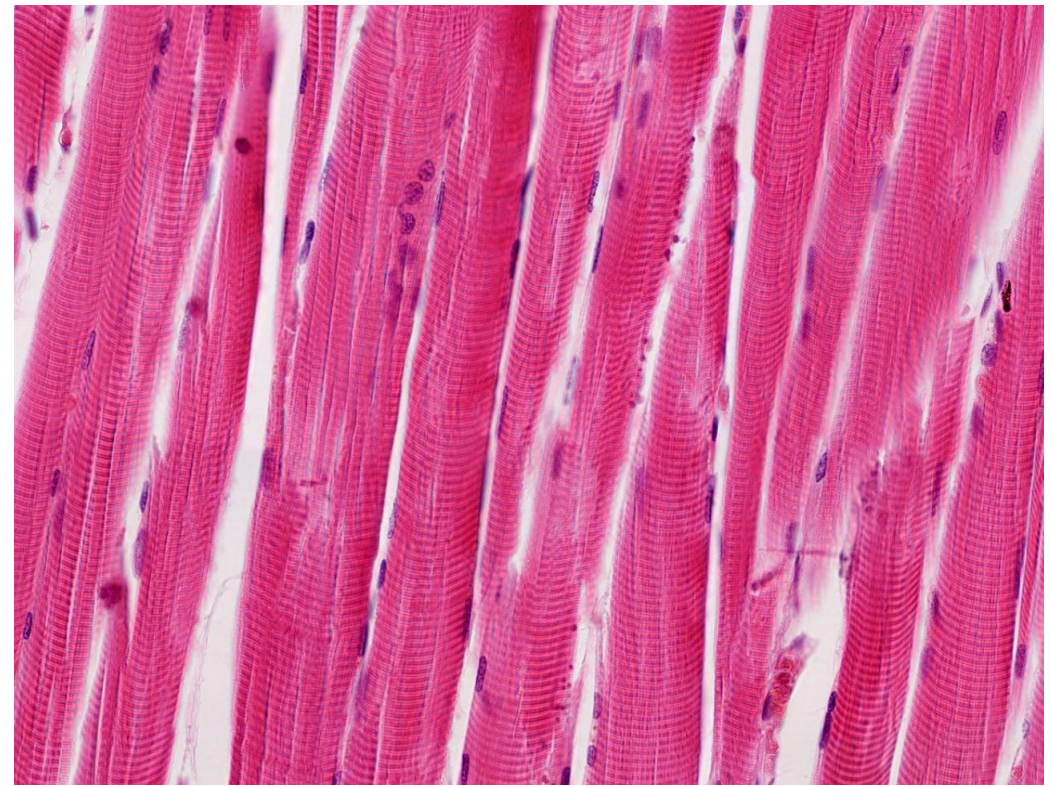

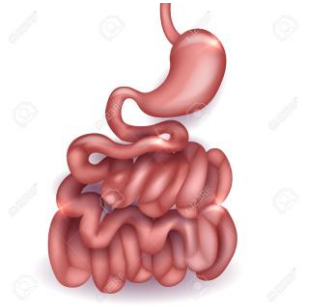

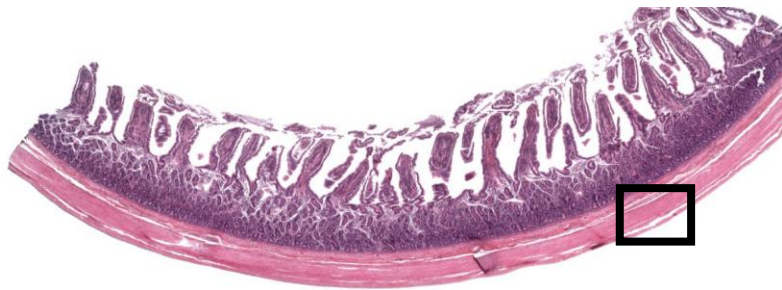

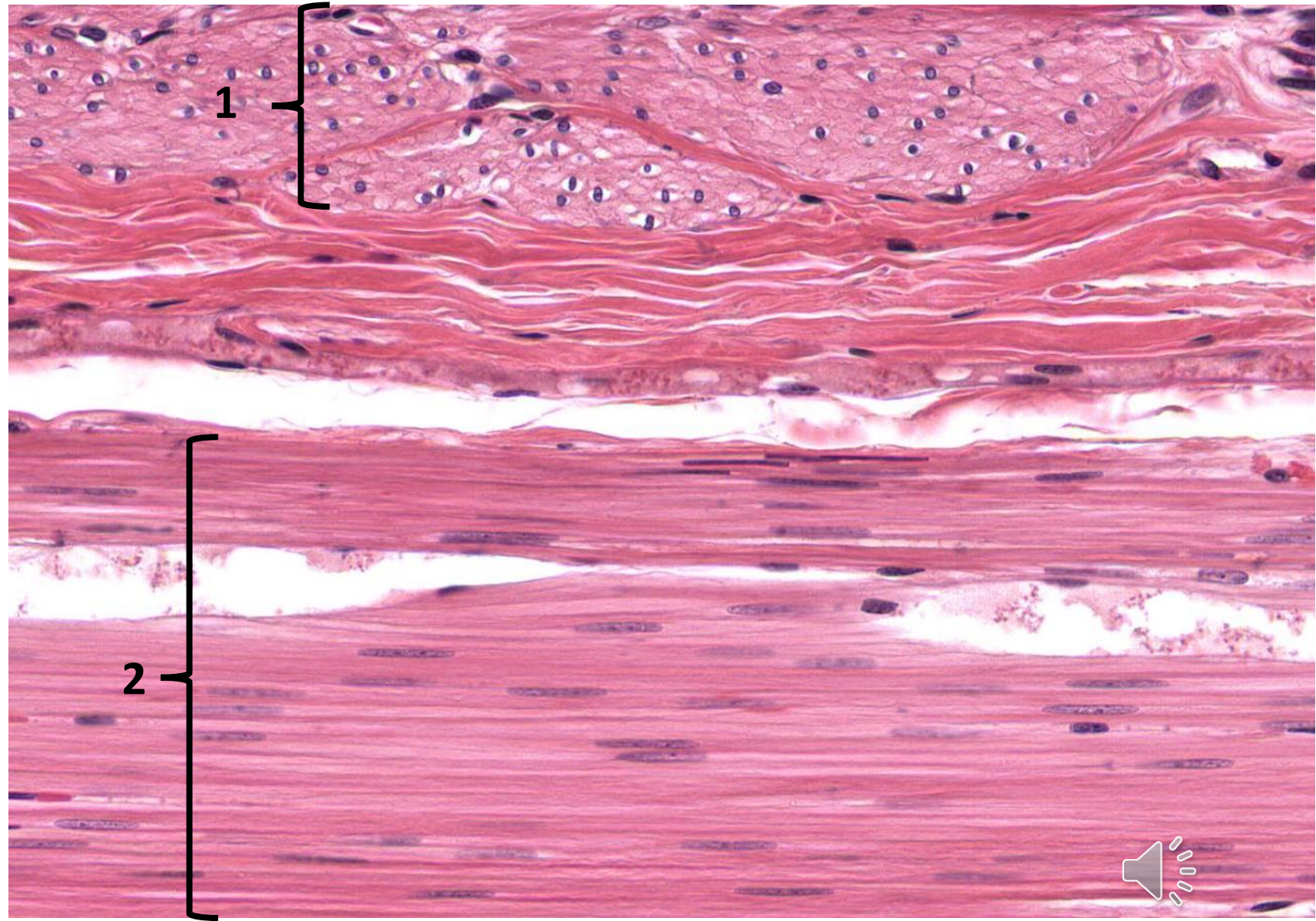

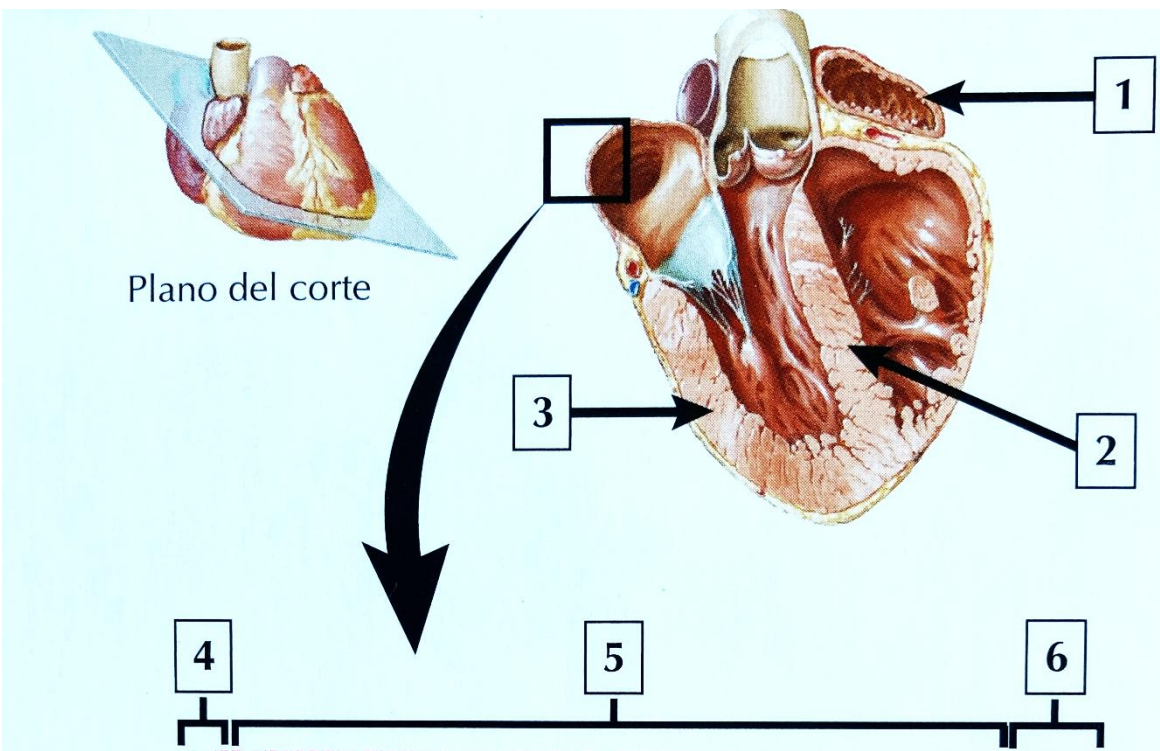

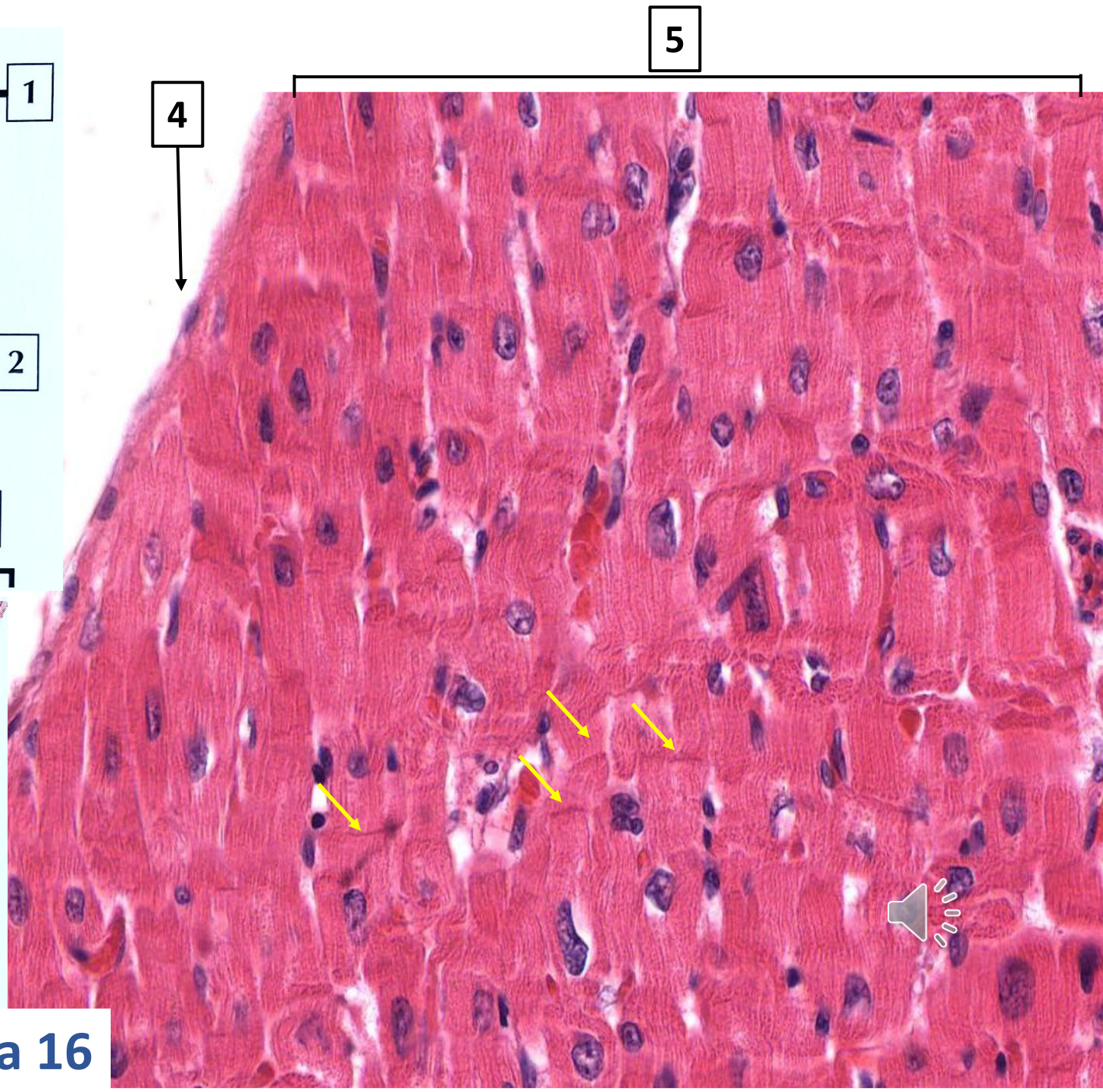

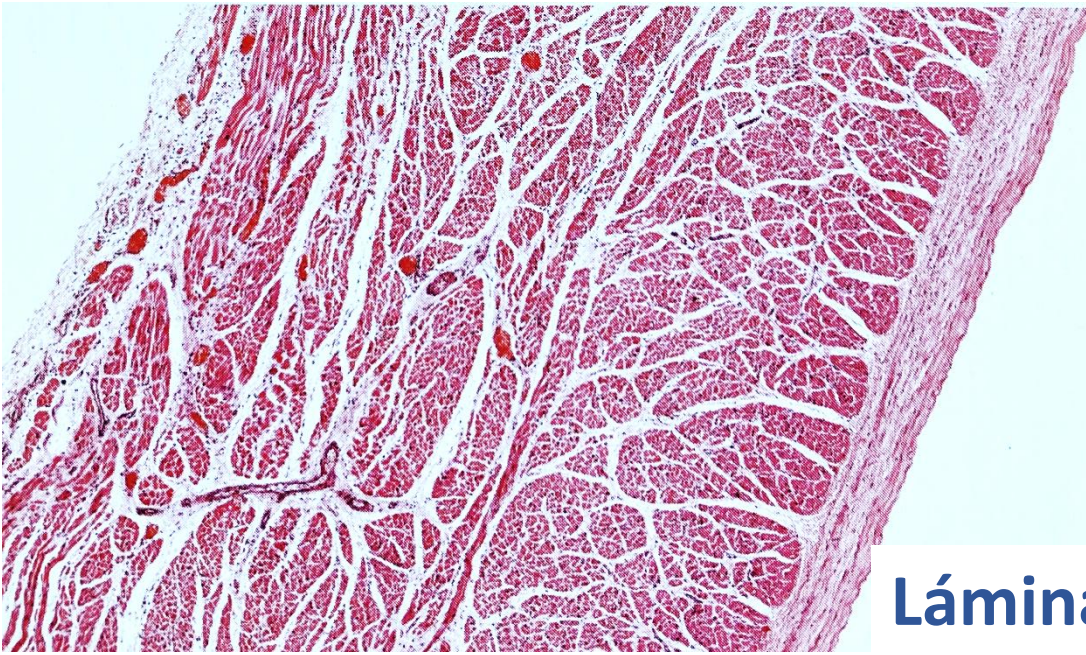

Lámina 16

NEURONA

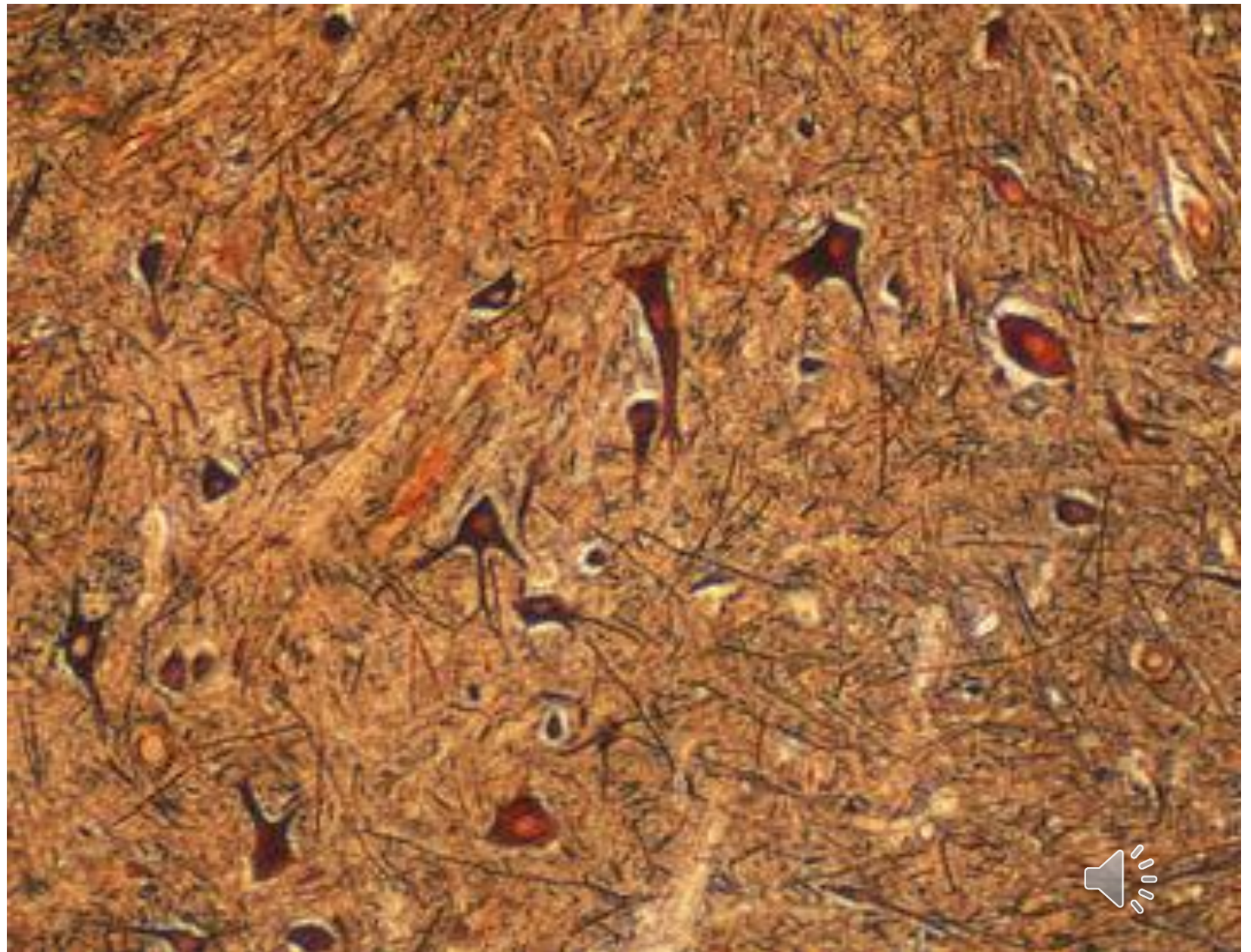

Lámina 17

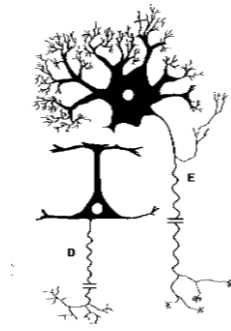

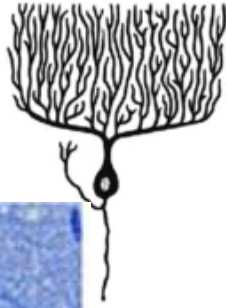

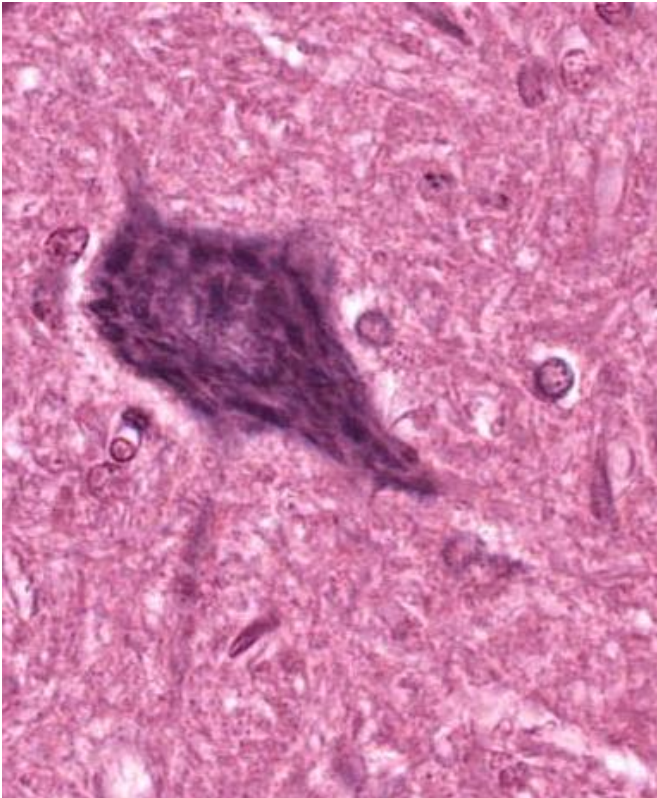

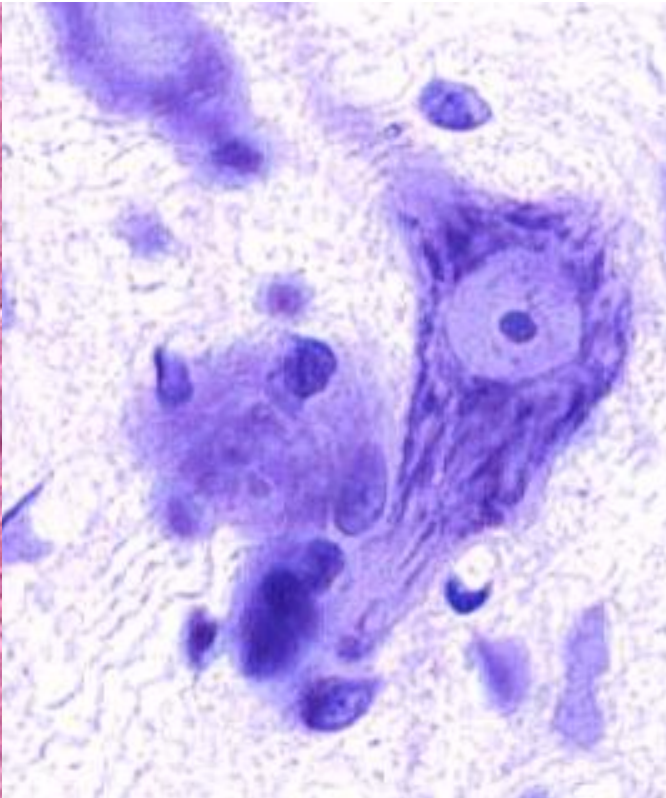

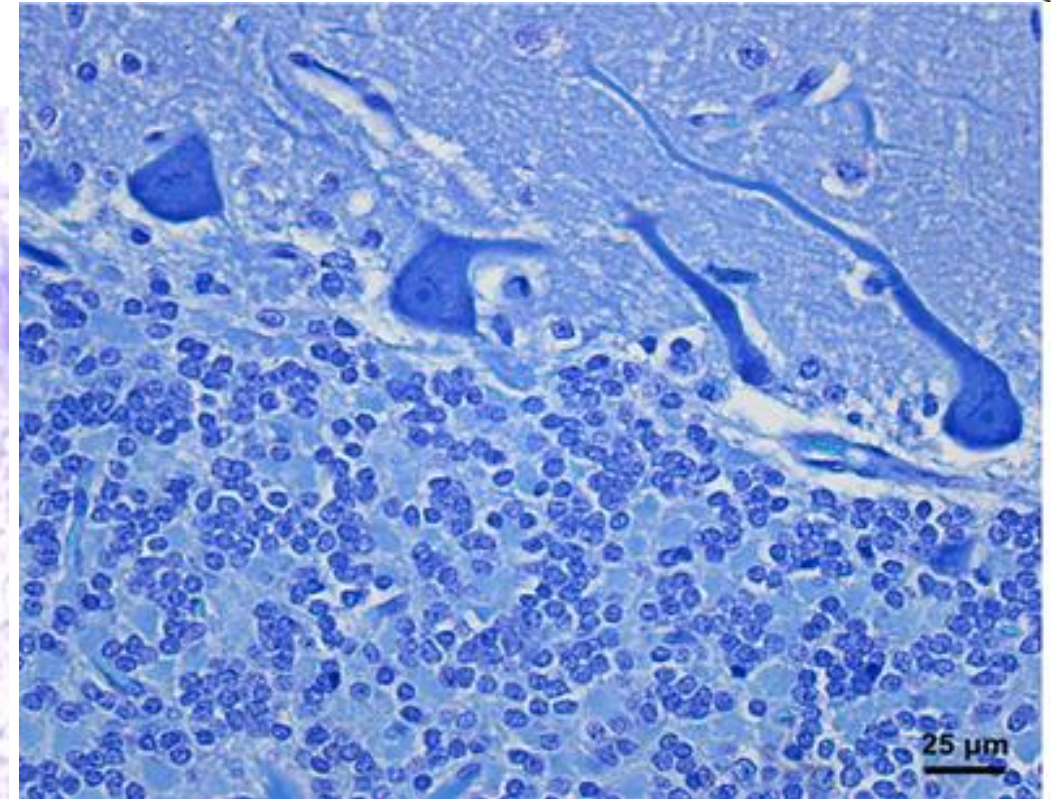

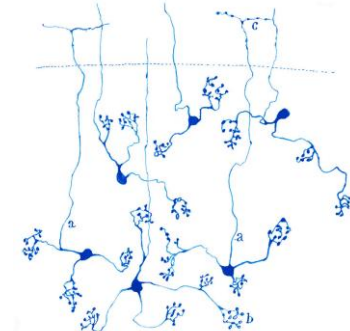

Lámina 18

